

Tuberculosis

The image features a solid green background. On the left side, there is a white rounded rectangular shape that extends horizontally across the middle of the frame. The word "Tuberculosis" is written in a bold, dark blue font within this white shape. Below the white shape, a thick, dark blue horizontal bar spans across the lower portion of the image.



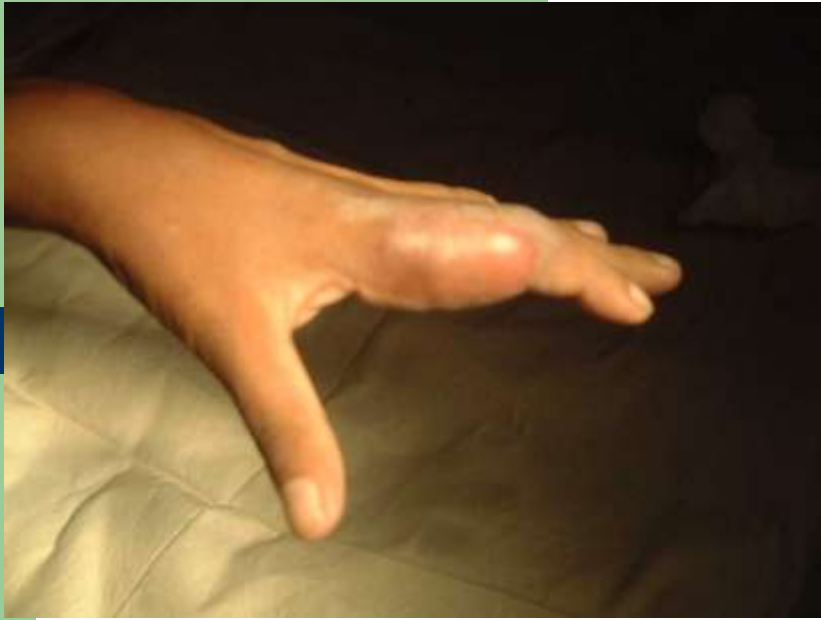

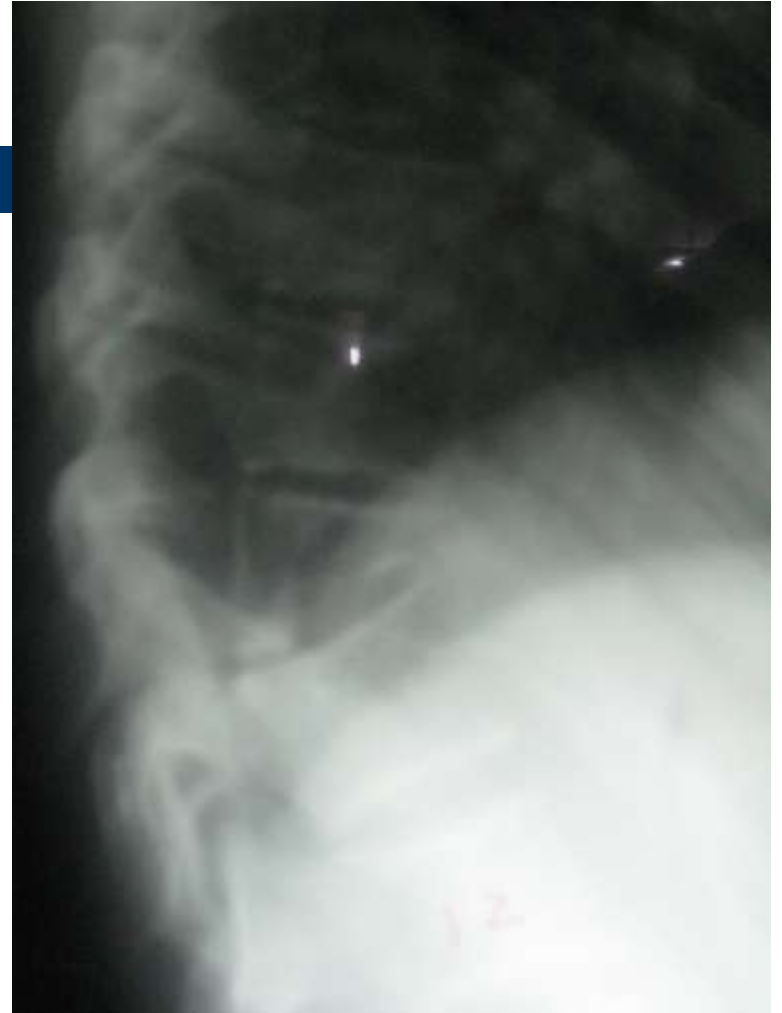

TB - Principles

- Extra-articular
- Intra-articular
- Vertebral

- Affects regions of growth and bones containing haemopoietic marrow

- Rarefaction

TB - Principles

- Chemotherapy
- Debridement